

# Case ALHYDRAN: Radiotherapy (after care)

## 1. Case study description

patient age	68 years
gender	female
diagnosis	mastectomy with axillary dissection
therapy after care	started with ALHYDRAN (3 times daily) immediately after radiotherapy

## 2. Evolution of the skin



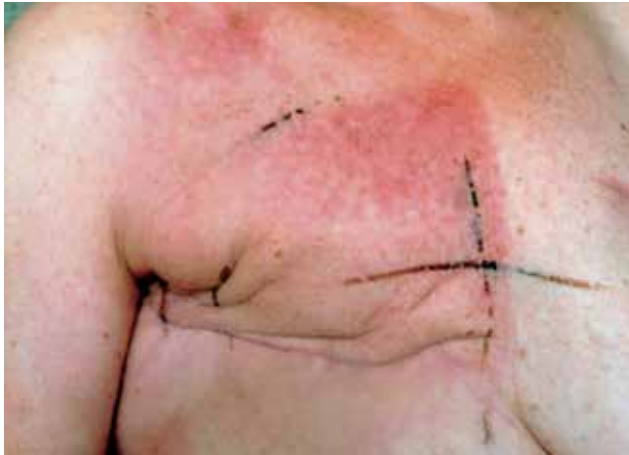

Start ALHYDRAN 3x daily



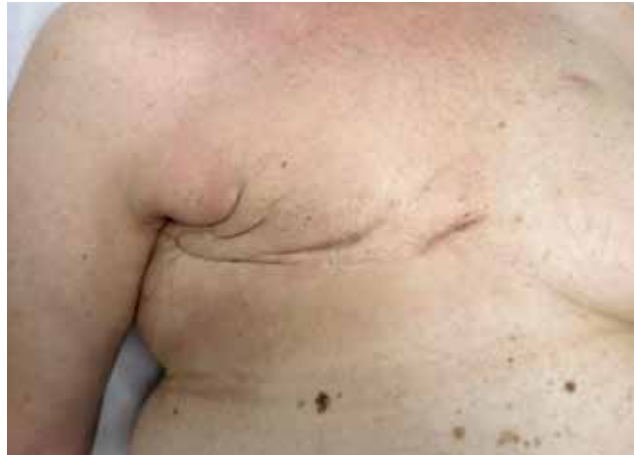

Operation area after 5 days, ALHYDRAN 3x daily

## 3. Conclusions medical team

- ALHYDRAN ensures that the radiated area is less inflamed, red and painful
- ALHYDRAN ensures that the skin heals optimally. As a result of the good and rapid healing, the follow-up phase can be started earlier
- ALHYDRAN is pleasant to use and simple to apply

## 4. Patient experience

- ALHYDRAN ensures less pain and redness
- There is noticeably rapid improvement to the radiated area
- ALHYDRAN is pleasant to use

Case study: Ms M. voor 't Hekke, Skin Therapist, Zwolle, the Netherlands